

Ribbon reinforced maxillary anterior bridge with composite pontic



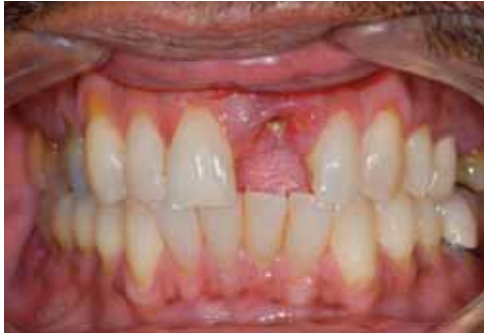

Before



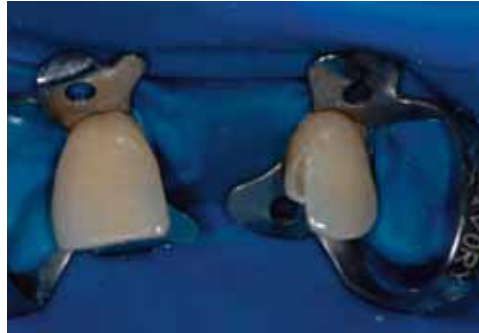

Tooth preparation



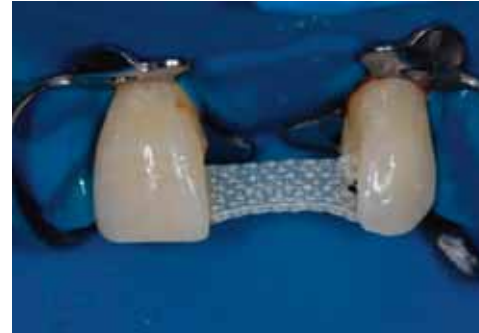

Ribbon framework



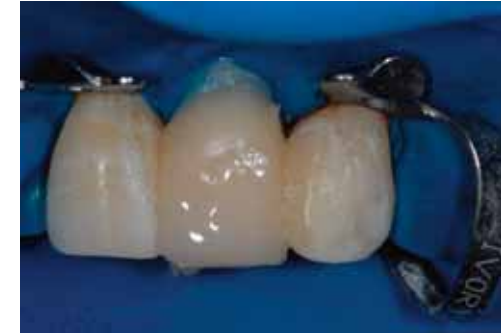

Building composite pontic



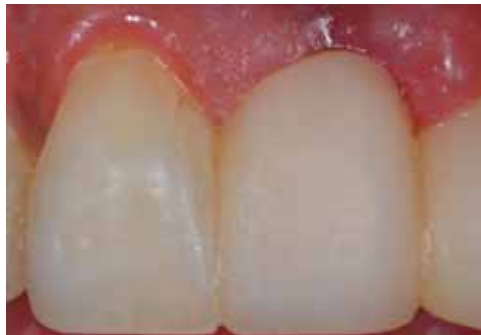

One week post-op



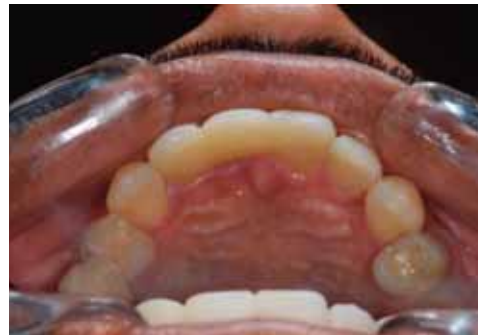

Lingual view



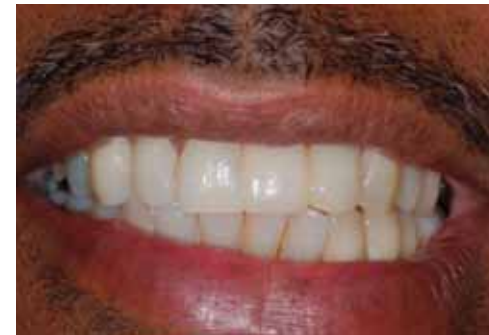

Finished

Case and photos courtesy of Dr. Zain Turner, Montreal, Canada www.TurnerDentistry.com