

Transitional composite bridge for an 18 year old waiting to eventually get an implant.



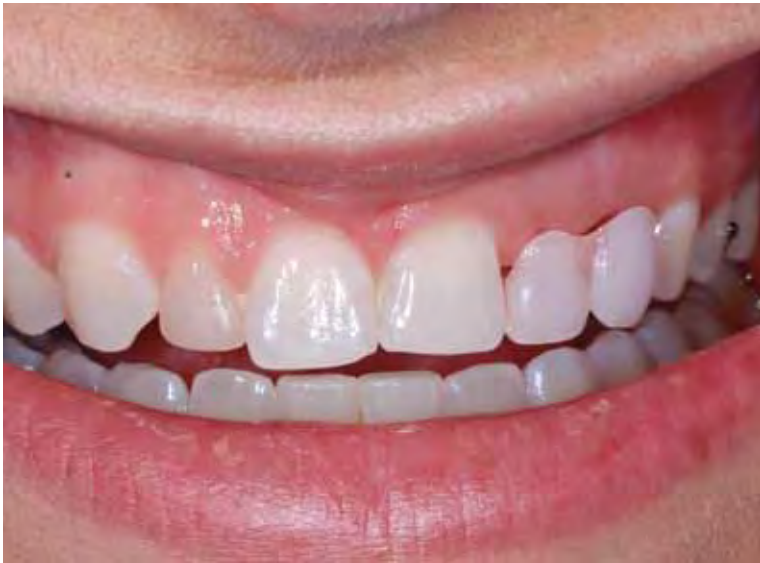

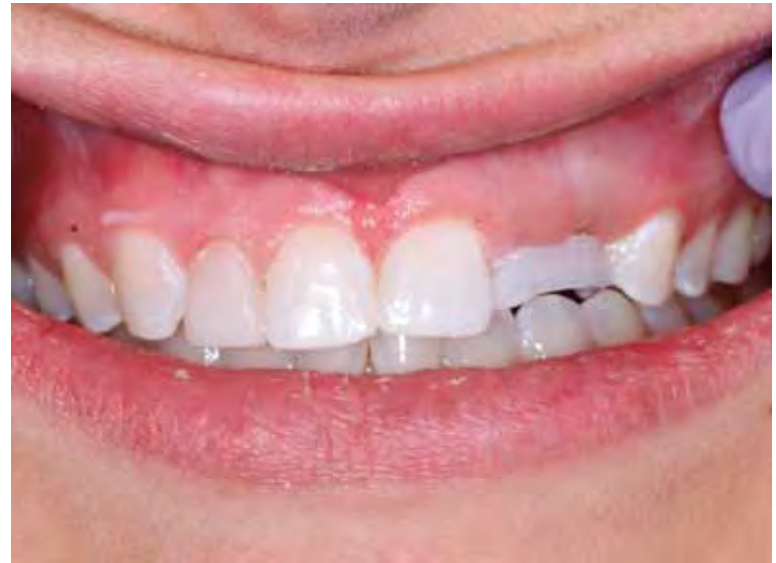

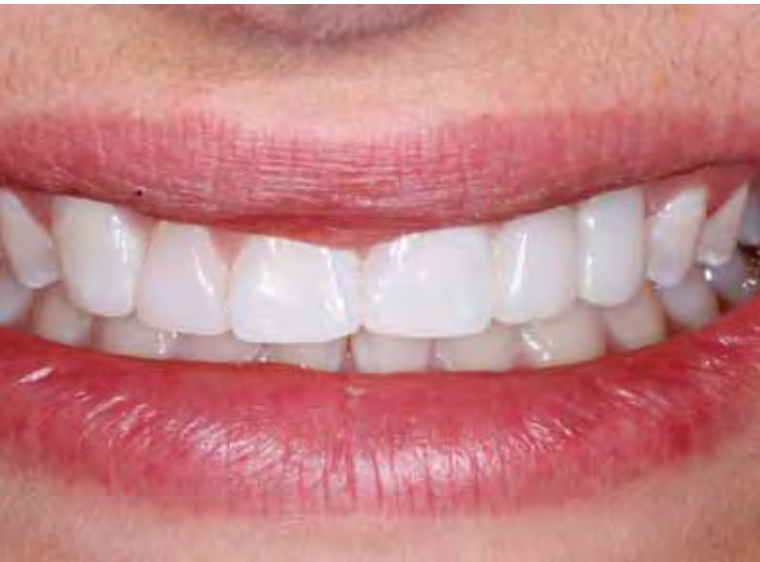

*Case by:  
Eric T. Carlson, D.D.S.  
Northwest Family Dental Center  
[www.northwestfamilydentalcenter.com](http://www.northwestfamilydentalcenter.com)*